CASE REPORT / ПРИКАЗ БОЛЕСНИКА

Adult-onset Still's disease and Muckle–Wells syndrome – two sides of the same coin?

Goran Radunović^{1,2}, Zoran Veličković¹, Jovan Jevtić^{2,3}, Slavica Pavlov-Dolijanović^{1,2}

¹Institute of Rheumatology, Belgrade, Serbia;

²University of Belgrade, Faculty of Medicine, Belgrade, Serbia;

³Institute of Pathology, Belgrade, Serbia

SUMMARY



Introduction Adult-onset Still's disease (AOSD), a systemic inflammatory disorder, often represents a heterogeneous entity and diagnosis requires the exclusion of mimicking disorders, including autoinflammatory diseases. We present a patient who meets the diagnostic criteria for AOSD and Muckle–Wells syndrome (MWS).

Case outline A 35-year-old male presented with lymphadenopathy and a chronic nonspecific rash, fever spikes, widespread arthralgia, and joint effusions. Laboratory results showed increased inflammation, leukocytosis, neutrophilia, thrombocytosis, and elevated liver enzymes, accompanied by negative immunoserological tests. Patient was diagnosed with AOSD and prednisone (15 mg/d), methotrexate (10 mg/w) and chloroquine (250 mg/d) are introduced in therapy. Due to refractory course, patient was introduced with anti IL-6 biological agent tocilizumab in 2014 (8 mg/kg monthly). However, after three doses, the drug is stopped due to disease exacerbation. In 2015, there was suspicion that there was another underlying disease from the autoinflammatory spectrum, but DNA analysis of the most common mutations in the NLRP3 gene was negative. In 2017, an ear, nose, and throat specialist confirmed bilateral sensorineural hearing loss, and in 2019, amyloidosis was confirmed after biopsy of the duodenum. Patient fulfilled a new-proposed diagnostic criteria for MWS and confirmation of mutation in *NLRP3* gene is not obligatory according to Eurofever registry.

Conclusion The symptoms of AOSD and MWS partly overlap, as well as their diagnostic criteria. In chronic refractory cases of AOSD, evaluation of diagnosis should be performed and autoinflammatory syndromes must be kept in mind.

Keywords: adult-onset Still's disease; Muckle–Wells syndrome; autoinflammatory diseases

INTRODUCTION

Adult-onset Still's disease (AOSD), a rare systemic inflammatory disorder, is often considered a part of the spectrum of the better-known systemic-onset juvenile idiopathic arthritis, with later age onset. The diagnosis is primarily clinical and necessitates the exclusion of a wide range of mimicking disorders. AOSD is a heterogeneous entity, usually presenting with high fever, arthralgia, typical salmon-pink skin rash, lymphadenopathy, and hepatosplenomegaly accompanied by systemic manifestations and hyperferritinemia. Clinical presentation is exceedingly variable and the disease has no clinical, biochemical, or radiological biomarker. The diagnosis is based on clinical and empirical evidence, with patients meeting inclusion and exclusion criteria and having negative immunoserological results [1, 2].

Autoinflammatory diseases are increasingly recognized and are in the differential diagnosis of many disease states [3]. Cryopyrinassociated periodic fever syndrome (CAPS) is a group of monogenetic diseases consisting of familial cold autoinflammatory syndrome and presenting with urticaria triggered by cold,

Muckle–Wells syndrome (MWS) with fever, hearing loss, rash and joint pain, and neonatal onset multisystem inflammatory disease, a severe neonatal disease. This CAPS entity represents a third most common autoinflammatory disease, besides familial Mediterranean fever and tumor necrosis factor receptor-associated periodic syndrome [4]. CAPS is associated with mutations in the NLRP3 gene (Nod-like receptor Family Pyrin Domain Containing 3) which encodes for protein cryopyrin. Cryopyrin associates with the apoptosis-associated speck like protein and pro-caspase 1 to form the NLRP3 inflammasome, which is important for activation of pro–interleukin 1 β (IL-1 β) to mature IL-1 β [5]. Consequently, CAPS can be treated with anti-IL-1 β therapy [6]. Some patients with more diffuse inflammatory symptoms together with NLRP3 mutations have been classified as "atypical" CAPS.

According to recently published papers, AOSD and CAPS (especially MWS) share a few similarities in pathogenesis. That explains a similar epidemiology, clinical presentations of both conditions which is difficult to differentiate and good response to anti IL-1 treatment [6, 7]. We describe a patient with inflammatory
 Received • Примљено:

 January 15, 2024

 Revised • Ревизија:

 April 16, 2024

 Accepted • Прихваћено:

 May 12, 2023

 Online first: May 16, 2024

Correspondence to:

Goran RADUNOVIĆ Institute of Rheumatology Resavska 69 11000 Belgrade Serbia **g.radunovic47@gmail.com**

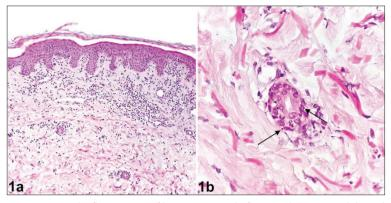

Figure 1. Mixed inflammatory infiltrate composed of neutrophils, eosinophils, and lymphocytes is present in the papillary and reticular dermis (1a); at high magnification, the presence of neutrophils within the sweat gland ducts (epitheliotropism) can be observed (arrow) (1b)

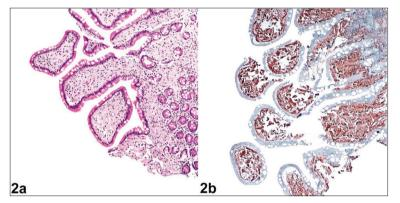

Figure 2. Eosinophilic deposits of amyloid are observed in the lamina propria of the duodenum (2a); immunohistochemical staining for amyloid A shows positivity (2b)

symptoms fulfilling a few proposed sets of diagnostic/ classification criteria of AOSD but also fulfilling a new proposed diagnostic criterion of MWS.

CASE REPORT

In late 1999, a 35-year-old man presented with chronic nonspecific maculopapular exanthema of the trunk, upper, and lower limbs, accompanied by axillar and inguinal lymphadenopathy. In 2000, the patient was admitted to the Clinic of Allergology and Immunology of the Clinical Centre of Serbia. Laboratory results showed increased markers of inflammation [erythrocyte sedimentation rate (ESR) and C-reactive protein (CRP)], leukocytosis, thrombocytosis and elevated hepatic enzymes [aspartate transferase (AST), alanine transferase (ALT), gammaglutamyl transferase]. After exclusion of hematological malignancies (lymph node and bone marrow biopsy was performed on two occasions) and infections (virus serologies, hemocultures, stool, and urine cultures were negative) patient was diagnosed with idiopathic chronic urticaria and reactive lymphadenopathy. In 2003, the patient was hospitalized twice during a short period: first at the Clinic of Dermatovenereology and then at the Institute of Rheumatology due to lymphadenopathy and chronic non pruritic urticaria resistant to treatment. Urticarial rash was associated with fever spikes (< 38°C), widespread arthralgia and left knee effusion. Analysis of the left knee aspirate showed nonspecific inflammatory synovial fluid. Laboratory results showed increased inflammation (ESR 48 mm/h, CRP 80 mg/l), leukocytosis (19.1 \times 10⁹/L), neutrophilia (12.5 \times 10⁹/L), thrombocytosis (654×10^9 /L), anemia of chronic disease and elevated enzymes, slight above upper reference limit (AST, ALT, lactate dehydrogenase), with negative immuno-serological tests: rheumatoid factor, anti-citrullinated protein antibodies, anti-double stranded DNA antibody, anti-Smith antibody, anti-SSA/ Ro autoantibodies, anti-SSB/La autoantibodies, antineutrophil cytoplasmic antibodies, and cryoglobulins. Ultrasound of the abdomen revealed slight hepatosplenomegaly, while conventional radiography of the knees, hands, and feet excluded chronic erosive arthritis. A specialist of infectious diseases and a hematologist were again consulted for exclusion of these diseases (most common tumor markers were negative). According to patient history, clinical findings and course of the disease, imaging techniques results and laboratory findings patient is diagnosed with AOSD; diagnosis is based on presence of lymphadenopathy, slight hepatosplenomegaly, leukocytosis, neutrophilia and thrombocytosis, elevated hepatic enzymes, non-erosive polyarthritis, fever, and atypical urticarial rash. The patient met the proposed

diagnostic and classification criteria for AOSD, as outlined by Cush et al. [8], Fautrel et al. [9], and Calabro, primarily using the Yamaguchi criteria. Prednisone (15 mg/d), methotrexate (10 mg/w) and chloroquine (250 mg/d) are introduced in the therapy. From 2003 to 2011 the patient was hospitalized at the Institute of Rheumatology several times due to persistent low-grade fever, articular and skin symptomatology, which were resistant to treatment (instead of chloroquine leflunomide was introduced, dosage of prednisone and methotrexate was increased with wide symptomatic therapy). According to literature, the first line treatment for chronic refractory (dominantly articular) of AOSD is IL-6 inhibitors and tocilizumab is proposed for further therapy [10]. Biological agent was introduced to therapy in 2014 (8 mg/kg monthly) and after three doses of tocilizumab, the drug was stopped due to disease exacerbation. Laboratory findings indicated intense increase in inflammatory markers, with marked leukocytosis, neutrophilia and thrombocytosis. Due to the exacerbation of the skin changes, skin biopsy was performed, and results showed urticaria with the mixed lymphocyte/neutrophil infiltration (Figure 1A and 1B).

At that time, the patient reported a bilateral hearing impairment which was a new symptom in clinical course of the disease, accompanied by persistent slight proteinuria (< 300 mg). All immune-serological tests for vasculitis and other systemic rheumatological conditions were negative These three manifestations – urticaria, hearing loss, and amyloidosis – were first described as *UDA syndrome* in 1962 by Muckle and Wells [11]. In July 2019, due to the chronic course of the disease and no response to previous therapy, there was a request from a rheumatologist to the Republic Expert Committee for Rare Diseases for anti IL-1 drug treatment (anakinra or canakinumab). However, this request was not approved, so patient continued to take 10 mg of prednisone daily and 15 mg of methotrexate, and this was the very last data from patient's medical record.

All procedures were carried out in compliance with the institutional and/or national research committees' ethical standards, as well as the 1964 Helsinki Declaration and its revisions or similar ethical standards. The patient provided written permission to publish all shown material.

DISCUSSION

The patient fulfilled a newly proposed diagnostic criteria for MWS and confirmation of mutation in *NLRP3* gene is not obligatory according to Eurofever registry [12, 13]. To the best of our knowledge, and after extensive literature search, only two papers are published about association of AOSD and MWS in the past ten years [14, 15], but the diagnosis was still uncleared in our patient only. However, authors of recently published papers report new mutation in *NLRP3* gene, thus, directing all of us to look for new mutations and variants [16, 17]. Both MWS and AOSD are characterized by urticaria which exhibit specific histological characteristics that distinguish them from urticaria not

REFERENCES

- Macovei LA, Burlui A, Bratoiu I, Rezus C, Cardoneanu A, Richter P, et al. Adult-Onset Still's Disease-A Complex Disease, a Challenging Treatment. Int J Mol Sci. 2022;23(21):12810.
 [DOI: 10.3390/ijms232112810] [PMID: 36361602]
- Rao S, Tsang LS, Zhao M, Shi W, Lu Q. Adult-onset Still's disease: A disease at the crossroad of innate immunity and autoimmunity. Front Med (Lausanne). 2022;9:881431. [DOI: 10.3389/ fmed.2022.881431] [PMID: 36072947]
- Navallas M, Inarejos Clemente EJ, Iglesias E, Rebollo-Polo M, Zaki FM, Navarro OM. Autoinflammatory diseases in childhood, part 1:

Srp Arh Celok Lek. 2024 May-Jun;152(5-6):289-292

associated with systemic diseases. Specifically, urticaria seen in MWS and AOSD is characterized by the presence of epitheliotropism (neutrophils within epithelial structures of the epidermis or eccrine sweat glands) [18]. The presence of epitheliotropism in skin biopsies of patients with urticaria should raise suspicion and warrant further investigations for underlying autoinflammatory conditions.

Both, MWS and AOSD, can present with secondary amyloid A (AA) amyloidosis as a complication [19]. It is characterized by the extracellular deposition of fibrils composed of fragments of the SAA protein; a major acutephase reactant protein primarily produced by hepatocytes. AA can be detected through histochemical staining with Congo red or immunohistochemical staining for AA (Figure 2A and 2B).

The symptoms of AOSD and CAPS, especially MWS, overlap, as well as diagnostic criteria, so different sets of criteria may be challenging. Our patient fulfilled the Yamaguchi (and other proposed) criteria, responded partially to higher doses of steroids and conventional synthetic disease-modifying antirheumatic drugs, with lymphadenopathy, hepatosplenomegaly and elevated liver enzymes supporting AOSD as primary diagnosis. Bilateral sensorineural hearing loss is suggestive for phenotypic CAPS/ MWS. Other characteristics such as arthralgia/arthritis, leukocytosis, thrombocytosis, neutrophilia and anemia can be seen in both conditions. Regarding the nonspecific urticarial rash as well as confirmed amyloidosis, they also can be seen in both conditions.

Unfortunately, the patient died at home, in late 2019; an autopsy was not performed, so a possible cause of death could be macrophage activation syndrome [20], the most severe complication, gastrointestinal bleeding, or a cardiovascular event.

The treatment of choice for both conditions, refractory AOSD and MWS, is IL-1 inhibition (anakinra or canakinumab), with canakinumab showing long-term efficacy and safety [21]. In September 2022, the first anti IL-1 drug (canakinumab) was registered in Serbia for pediatric monogenic autoinflammatory diseases as well as refractory AOSD. In chronic refractory cases of AOSD, evaluation of diagnosis should be performed, and autoinflammatory syndromes must be kept in mind in differential diagnosis because both diseases are highly heterogeneous and share wide similarities.

Conflict of interest: None declared.

monogenic syndromes. Pediatr Radiol. 2020;50(3):415–30. [DOI: 10.1007/s00247-019-04536-9] [PMID: 32065272]

- Schutt C, Siegel DM. Autoinflammatory Diseases/Periodic Fevers. Pediatr Rev. 2023;44(9):481–90. [DOI: 10.1542/pir.2022-005635] [PMID: 37653132]
- Moltrasio C, Romagnuolo M, Marzano AV. NLRP3 inflammasome and NLRP3-related autoinflammatory diseases: From cryopyrin function to targeted therapies. Front Immunol. 2022;13:1007705. [DOI: 10.3389/fimmu.2022.1007705] [PMID: 36275641]

again. In 2015, for the first time, there was suspicion about

another underlying disease, and blood sample for DNA

analysis is sent to a foreign laboratory for testing for the

most common mutations in NLRP3 gene, but the tests was

negative. In 2016, the patient was prescribed with anti-

gout agent colchicine 0.6 mg daily with dosage increase up

to 1.8 g daily in 2018, with poor medication compliance.

Regarding the clinical course of the disease, in 2017 an

ear, nose, and throat specialist confirmed bilateral sen-

sorineural hearing loss after severe hearing impairment.

Serum amyloid A (SAA) was highly increased in the sera

of the patient in April 2019 (968 mg/L, cut off 6.4), biopsy

of abdominal fat pad was inconclusive due to severe weight

loss, but amyloidosis is definitely confirmed after biopsy

- Romano M, Arici ZS, Piskin D, Alehashemi S, Aletaha D, Barron KS, et al. The 2021 EULAR/American College of Rheumatology points to consider for diagnosis, management and monitoring of the interleukin-1 mediated autoinflammatory diseases: cryopyrinassociated periodic syndromes, tumour necrosis factor receptorassociated periodic syndrome, mevalonate kinase deficiency, and deficiency of the interleukin-1 receptor antagonist. Ann Rheum Dis. 2022;81(7):907–21. [DOI: 10.1136/annrheumdis-2021-221801] [PMID: 35623638]
- Efthimiou P, Kontzias A, Hur P, Rodha K, Ramakrishna GS, Nakasato P. Adult-onset Still's disease in focus: Clinical manifestations, diagnosis, treatment, and unmet needs in the era of targeted therapies. Semin Arthritis Rheum. 2021;51(4):858–74. [DOI: 10.1016/j.semarthrit.2021.06.004] [PMID: 34175791]
- Cush JJ, Medsger TA Jr, Christy WC, Herbert DC, Cooperstein LA. Adult-onset Still's disease. Clinical course and outcome. Arthritis Rheum. 1987;30(2):186–94. [DOI: 10.1002/art.1780300209] [PMID: 3827959]
- Fautrel B, Zing E, Golmard JL, Le Moel G, Bissery A, Rioux C, et al. Proposal for a new set of classification criteria for adult-onset still disease. Medicine (Baltimore). 2002;81(3):194–200. [DOI: 10.1097/00005792-200205000-00003] [PMID: 11997716]
- Sota J, Vitale A, Lopalco G, Pereira RMR, Giordano HF, Antonelli IPB, et al. Efficacy and safety of tocilizumab in adult-onset Still's disease: Real-life experience from the international AIDA registry. Semin Arthritis Rheum. 2022;57:152089.
- [DOI: 10.1016/j.semarthrit.2022.152089] [PMID: 36063578]
 11. Muckle TJ, Wells M. Urticaria, deafness, and amyloidosis: a new heredo-familial syndrome. Q J Med. 1962;31:235–48.
 [PMID: 14476827]
- Kuemmerle-Deschner JB, Ozen S, Tyrrell PN, Kone-Paut I, Goldbach-Mansky R, Lachmann H, et al. Diagnostic criteria for cryopyrin-associated periodic syndrome (CAPS). Ann Rheum Dis. 2017;76(6):942–7. [DOI: 10.1136/annrheumdis-2016-209686] [PMID: 27707729]
- Levy R, Gérard L, Kuemmerle-Deschner J, Lachmann HJ, Koné-Paut I, Cantarini L, et al; for PRINTO and Eurofever. Phenotypic and genotypic characteristics of cryopyrin-associated periodic syndrome: a series of 136 patients from the Eurofever Registry. Ann Rheum Dis. 2015;74(11):2043–9. [DOI: 10.1136/ annrheumdis-2013-204991] [PMID: 25038238]

- Eriksson P, Jacobs C, Söderkvist P. A patient with a phenotype of adult-onset still disease, but a genotype typical of cryopyrinassociated periodic fever syndrome. J Rheumatol. 2013;40(9):1632– 3. [DOI: 10.3899/jrheum.130325] [PMID: 23997005]
- Solís Marquínez MN, García Fernández E, Morís de la Tassa J. Periodic fever: From Still's disease to Muckle–Wells syndrome. Reumatol Clin (Engl Ed). 2019;15(5):e39–e40. [Article in English, Spanish] [DOI: 10.1016/j.reuma.2017.04.008] [PMID: 28583784]
- Ocampo V, Ortiz-Sierra MC, Echeverri AF, Posso-Osorio I, Suso JP, Tobón GJ. An Adult Patient With a Novel Mutation in NLRP3 Gene Associated With Cryopyrin-Associated Periodic Syndrome Mimicking Adult-Onset Still Disease. J Clin Rheumatol. 2018;24(3):158–9. [DOI: 10.1097/RHU.000000000000629] [PMID: 29239927]
- Shangguan Y, Ding X, Ma L, Cai YX, Xiang S, Huang XF, et al. Clinical and Genetic Spectrum of Nine Cases of NLRP3-Associated Autoinflammatory Disease (NLRP3-AID) and Identification of One Novel NLRP3 Mutation by Genetic Variation Analyses. J Immunol Res. 2024;2024:5722548. [DOI: 10.1155/2024/5722548] [PMID: 38481988]
- Broekaert SM, Böer-Auer A, Kerl K, Herrgott I, Schulz X, Bonsmann G, et al. Neutrophilic Epitheliotropism is a Histopathological Clue to Neutrophilic Urticarial Dermatosis. Am J Dermatopathol. 2016;38(1):39–49. [DOI: 10.1097/DAD.000000000000390] [PMID: 26317390]
- Rodrigues F, Cuisset L, Cador-Rousseau B, Giurgea I, Neven B, Buob D, et al. AA amyloidosis complicating cryopyrin-associated periodic syndrome: a study of 86 cases including 23 French patients and systematic review. Rheumatology (Oxford). 2022;61(12):4827–34. [DOI: 10.1093/rheumatology/keac145] [PMID: 35262642]
- Bozic K, Elez M, Glisic B. Macrophage activation syndrome complicating early course of adult-onset Still's disease. Srp Arh Celok Lek. 2021;149(1–2):74–7. [DOI: 10.2298/SARH1908060838]
- Kuemmerle-Deschner JB, Kallinich T, Henes J, Kortus-Götze B, Oommen PT, Rech J, et al. Long-term safety and effectiveness of canakinumab in patients with monogenic autoinflammatory diseases: results from the interim analysis of the RELIANCE registry. RMD Open. 2024;10(1):e003890.

[DOI: 10.1136/rmdopen-2023-003890] [PMID: 38360038]

Стилова болест одраслих и Макл-Велсов синдром – две стране исте медаље?

Горан Радуновић^{1,2}, Зоран Величковић¹, Јован Јевтић^{2,3}, Славица Павлов-Долијановић^{1,2}

¹Институт за реуматологију, Београд, Србија;

²Универзитет у Београду, Медицински факултет, Београд, Србија; ³Институт за патологију, Београд, Србија

САЖЕТАК

Увод Стилова болест одраслих је системско запаљенско обољење код којег постављање дијагнозе захтева претходно искључивање сличних обољења као што су аутозапаљенске болести. Приказаћемо болесника са системском запаљенском болешћу који истовремено испуњава дијагностичке критеријуме за Стилову болест одраслих и Макл-Велсов синдром.

Приказ болесника Код 35-годишњег мушкарца се манифестовала лимфаденопатија са хроничним неспецифичним кожним променама, скоковима повишене телесне температуре, боловима и отоцима зглобова. У лабораторијским анализама су виђени повишени маркери запаљења, леукоцитоза, неутрофилија, тромбоцитоза и повишени јетрени ензими, док су сви имуносеролошки тестови били негативни. Постављена је дијагноза Стилове болести одраслих и у терапију су укључени пронисон[®] (15 *mg/d*), метотрексат (10 *mg/n*) и хлороквин (250 *mg/d*). Због рефракторног тока болести, 2014. године је укључен биолошки анти *IL*-6 лек тоцилизумаб (8 *mg/kg* месечно), али је лек обустављен после три дозе због погоршања болести. Током 2015. године постављена је сумња на друго обољење из спектра аутозапаљенских болести, али је ДНК анализа најчешћих мутација у гену *NLRP3* била негативна. Специјалиста ОРЛ је 2017. године потврдио дијагнозу обостраног сензоринеуралног оштећења слуха, а 2019. године је потврђена и дијагноза амилоидозе на основу биопсије дуоденума. На основу нових симптома, болесник је испунио новопредложене дијагностичке критеријуме за Макл–Велсов синдром и потврда мутације у *NLRP3* гену није била неопходна за дијагнозу.

Закључак Симптоми Стилове болести одраслих и Макл-Велсовог синдрома делимично се преклапају, као и њихови дијагностички критеријуми. Потребна је реевалуација дијагнозе Стилове болести код свих болесника са рефракторним током болести, са освртом на аутозапаљенске болести.

Кључне речи: Стилова болест одраслих; синдром Макл-Велс; аутозапаљенске болести