

ORIGINAL ARTICLE / ОРИГИНАЛНИ РАД

Lymphocytic infiltration as a prognostic factor in papillary thyroid carcinoma

Aleksandar Filipović¹, Ljiljana Vučković²¹University of Montenegro, Faculty of Medicine, Clinical Centre of Montenegro, Department of Endocrine Surgery, Podgorica, Montenegro;²University of Montenegro, Faculty of Medicine, Clinical Centre of Montenegro, Department of Pathology, Podgorica, Montenegro **SUMMARY**

Introduction/Objective We examine the prognostic significance and association between lymphocytic infiltration and papillary thyroid carcinoma. This manuscript aims to establish whether the presence of lymphocytic infiltration in the classical type of papillary thyroid carcinoma is a favorable prognostic factor for survival.

Methods This is a retrospective study of patients treated for papillary thyroid carcinoma at the Clinical Centre of Montenegro over a period of seven years (2010–2017). A total of 105 patients aged 12 to 84 years were included in the study, of which 74% showed concomitant histological evidence of lymphocytic infiltration. The patients were divided into two groups – one with lymphocytic infiltration and the other without it. Anti-CD3 and anti-CD20 antibodies were used to identify T and B lymphocytes. The prognostic outcome was assessed using the Kaplan–Meier survival plots.

Results The cohort with lymphocytic infiltration revealed a lower frequency of extrathyroidal invasion ($p < 0.0001$), nodal metastases ($p < 0.0001$), and the absence of distant metastases, compared with those without lymphocytic infiltration. Chronic lymphocytic thyroiditis is a favorable prognostic factor for survival in our examined group ($p < 0.0001$).

Conclusion The present study shows that immune reaction involving lymphocytic infiltration plays a role in extrathyroidal tumor growth and development of nodal and distant metastases in patients with papillary thyroid cancer. The presence of lymphocytic infiltration is a favorable factor for survival in the classical form of papillary thyroid carcinoma.

Keywords: papillary thyroid carcinoma; lymphocytic infiltration; prognostic factors

INTRODUCTION

Lymphocytic infiltrates (LI) may be found in the context of or surrounding a variety of malignancies and are commonly believed to represent the host's immune response to the tumor [1]. A more favorable clinical evolution has been reported in various malignancies when associated with LI [2]. Heterogeneous immune infiltrates have been shown in diverse tissue types and may portend an improved prognosis [3, 4]. Different types of tumor-associated lymphocytes have been identified in thyroid cancer [5]. These consist of cells of the immune system, macrophages, mast cells, and neutrophils, and are associated with an adaptive immune response (T and B cells) [6]. Several studies have shown that patients whose tumors are not infiltrated by lymphocytes present a high recurrence rate, suggesting that the presence of lymphocytes in the thyroid tumor microenvironment indicate a favorable prognosis [7]. The results from a meta-analysis investigating the correlation between papillary thyroid carcinoma and Hashimoto's thyroiditis revealed that thyroiditis was more frequently observed in papillary thyroid cancer than in benign thy-

roid diseases, and cancer patients with thyroiditis had a longer duration of recurrence-free survival [8]. According to the current classifications of the World Health Organization, papillary carcinoma is the most frequent type of differentiated thyroid carcinoma. Differentiated thyroid cancer is a suitable model to study tumor-associated macrophages, as they are associated with signs of immune reaction, including LI. Surgery represents primary and basic treatment for papillary thyroid cancer. The occurrence of LI in patients with papillary carcinoma has been reported to predict fewer recurrences and improved survival [9].

The aim of our study is to determine the statistical relationship between groups with and without lymphocytic infiltration, from a retrospective review of our series of 105 patients with the classical type of papillary thyroid carcinoma, treated at the Clinical Centre of Montenegro from 2010 to 2017, and to establish whether the presence of lymphocytic infiltration in the classical type of papillary thyroid carcinoma is a favorable prognostic factor for survival.

Received • Примљено:

May 9, 2017

Revised • Ревизија:

September 4, 2017

Accepted • Прихваћено:

September 6, 2017

Online first: September 15, 2017**Correspondence to:**

Aleksandar FILIPOVIĆ
Department of Endocrine Surgery
Clinical Centre of Montenegro
Faculty of Medicine
University of Montenegro
Ljubljanska 1, 20000 Podgorica
Montenegro
a.filipovic@t-com.me

METHODS

This study was done at the Surgery Clinic of the Clinical Centre of Montenegro, and all data are from the history of diseases. This is a retrospective cohort study of patients treated for papillary thyroid carcinoma at the Clinical Centre of Montenegro over a period of seven years (2010–2017). A total of 105 patients aged 12 to 84 years were included in the study. Including factors are all patients with the classical type of papillary thyroid carcinoma. Excluding factors are all subtypes of papillary carcinoma – follicular, medullar, and anaplastic carcinomas. Based on insight into the medical documentation and medical history, the official pathohistological logbook of the Clinic of Pathology of the Clinical Centre of Montenegro, and the electronic database of the patients, we have collected all data regarding the following: age, sex, tumor size, presence of the lymph or distant metastases, histopathologic characteristics of the tumor, surgical treatment, tumor invasion, multicentric tumors, and clinical feature classification of tumors (tumor, node, metastasis). This study was carried out in archival, paraffin-embedded tissues from 105 patients with the classical form of papillary carcinoma. All the patients underwent a total thyroidectomy and central lymph node dissection, adjuvant radioactive iodine-131 therapy, and postoperative L-thyroxine TSH-suppressive therapy. After surgery, distant metastases were diagnosed, where, in addition to high serum thyroglobulin levels, the metastatic tissue was localized by total body scanning and other imaging tests (X-rays, computed tomography scan). A diagnosis of regional lymph node recurrence was made when ultrasound evidence of suspicious lymph nodes was confirmed by either radioiodine uptake or a cytological finding of neoplastic epithelial cells in a lymph node.

Patients were classified on the extent of disease at presentation as class I – patients with intrathyroid disease, class II – patients with positive cervical lymph nodes, class III – patients with extrathyroid tumor invasion, and class IV – patients with distant metastases. The patients were divided into two groups – those with or without lymphocytic infiltration. Both groups were mutually compared for their prognostic factors.

The group of patients with the presence of lymphocytic infiltration was divided into four groups of various extent of lymphocytic infiltration. The follow-up period was between six and 84 months.

The diagnosis of differentiated thyroid carcinoma was made according to the WHO criteria [10]. At the Institute of Pathology of the Clinical Centre of Montenegro, the samples obtained by surgical resection were fixed in 10% buffered formalin, then molded into paraffin blocks from which semi-serial cuts 3 μ m thick were obtained. Based on hematoxylin and eosin processing of the sample, one molded extract from each processed case was obtained of the bordering area of non-necrotic tumor tissue and thyroid gland tissue.

The occurrence of peritumoral LI or Hashimoto's thyroiditis was recorded. The group of patients with the presence of lymphocytic infiltration was divided into four

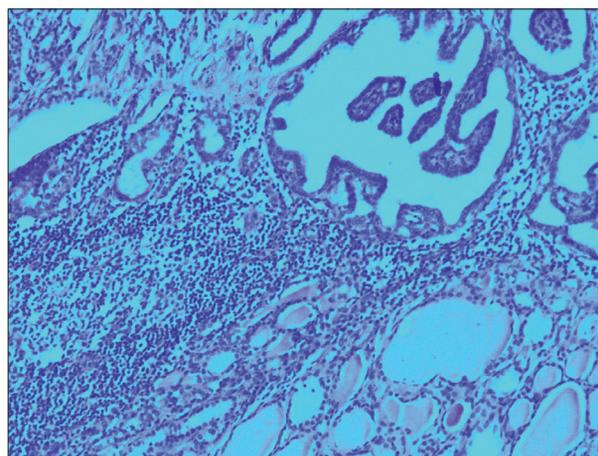

Figure 1. Lymphocytic infiltration – grade IV (H&E; $\times 10$)

groups by various extent of lymphocytic infiltration. The degree of lymphocytic infiltration varied from a small number of lymphocytes (grade I), islands of lymphocytic infiltration in or around the tumor (grade II), thyroid tissue surrounding groups of a large number of lymphocytes (grade III), to Hashimoto's thyroiditis (grade IV) (Figure 1), characterized by the presence of Hürthle cells and a varying degree of acini atrophy. Identification of lymphocytes was done on hematoxylin and eosin-stained slides and confirmed using anti-CD3 and anti-CD20 antibodies for identification of T and B lymphocytes. All antibodies were obtained from Dako (Copenhagen, Denmark).

Student's t-test was used for comparison of clinical and pathological parameters between the groups. The survival curve (Kaplan–Meier) was used for comparing time-dependent variables (survival, death). Prognostic outcome was assessed using the Kaplan–Meier survival plots. The quantitative variables were expressed as mean \pm standard deviation, while the categorical ones were presented as percentages. A univariate Cox regression analysis was performed in order to determine which variables were significantly associated with survival. Statistical analyses were performed using SPSS for Windows, Version 15.0 (SPSS Inc., Chicago, IL, USA).

RESULTS

Histological evidence of lymphocytic infiltration was found in 74% of the patients evaluated. The mean or median age at diagnosis did not differ between the cohorts. Our series showed that lymphocytic infiltration could be identified in the thyroid tissue of patients of all ages, with the highest prevalence noted in the fifth decade of life.

Factors with a significant impact on survival rate include age, sex, size of tumor, invasiveness, and lymphogenic and hematogenic metastases, as shown in Table 2. The median tumor size was 20 mm in the group with lymphocytic infiltration, with a range of 3–60 mm. In the group without lymphocytic infiltration, median tumor size was 35 mm, with a range of 4–140 mm.

Table 1. Clinical characteristics and clinical stages of disease in patients with papillary thyroid carcinoma associated with lymphocytic infiltration (LI) or without it

Variable	LI present 78 (74%)	LI absent 27 (26%)	P
Age (years)	12–84 (48 ± 36)	25–72 (49 ± 23)	No significance (NS)
Sex (male:female)	1:7	1:4	< 0.0001
Tumor size (mm)	3–60 (20)	4–140 (35)	< 0.0001
Lymph metastases	21 (27%)	5 (18%)	NS
Distant metastases	0	4 (15%)	< 0.0001
Multicentric	11(14%)	4 (15%)	NS
Tumor invasion	8 (10%)	9 (33%)	< 0.0001
Stage I	37 (48%)	10 (37%)	NS
Stage II	25 (32%)	4 (15%)	NS
Stage III	7 (9%)	6 (22%)	< 0.0001
Stage IV	9 (11%)	7 (26%)	< 0.0001

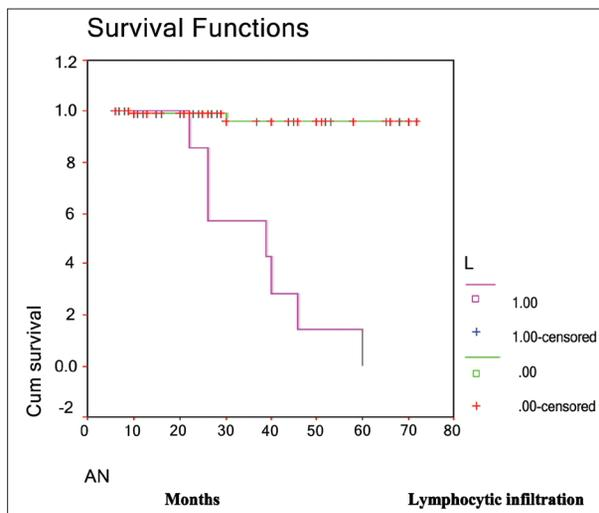

**Figure 2.** Data on disease-free survival and cancer-specific survival for the respective cohorts, with and without lymphocytic infiltration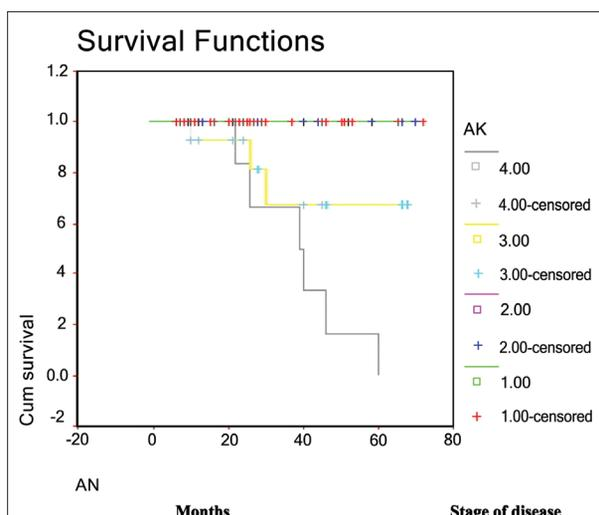 **Figure 3.** Comparison of disease-free survival of patients in different stages of the disease, showing a significant difference in the fourth stage

By means of univariate analysis, we found that factors with a significant impact on survival rate and shorter survival rate include age ($p < 0.0001$), tumor size ($p < 0.018$), regional tumor infiltration ($p < 0.0001$), and hematogenic metastases ($p < 0.049$).

In our study of age > 45 years, male, tumors up to 30 mm in size are a worse significant prognostic factor for survival ($p < 0.0001$).

A greater female preponderance was noted in the group with lymphocytic infiltration. At diagnosis, patients with lymphocytic infiltration tend to have more limited disease, with a significantly lower frequency of extrathyroidal invasion (10% vs. 33%), distant metastases (0% vs. 15%), and better survival compared to those without lymphocytic infiltration (Figure 2). The average overall survival was 97.3%. The average cancer-specific survival in the group with lymphocytic infiltration was 95%. The average cancer-specific survival in the group without lymphocytic infiltration was 72%.

There was no distant metastases occurrence in the group with lymphocytic infiltration.

The cohort without lymphocytic infiltration had a higher proportion of patients in the fourth stage of the disease ($p < 0.0001$), compared to those with lymphocytic infiltration (Figure 3).

DISCUSSION

The etiological ratio between thyroid carcinoma and lymphocytic infiltration remains a cause for concern. The presence of lymphocytic infiltration was noted in four fifths of our series of patients with papillary carcinoma.

The prognosis of thyroid cancer with Hashimoto's thyroiditis is better than that of patients with thyroid cancer alone [11]. About 75% of patients with papillary thyroid cancer had lymphocytic infiltration of the thyroid gland, and this group with infiltration had a high frequency of positive anti-thyroid antigen antibody, mild extent of the tumor at diagnosis, and better prognosis of non-recurrence of the tumor [12]. A character of infiltrated lymphocytes is cytotoxic T cells with natural or lymphokine-associated killer activity acting as carcinoma cell killers and secreting cytokines, such as interleukin-1, which inhibit thyroid carcinoma cell growth.

In the 10-year follow-up of patients with differentiated thyroid carcinoma, Matsubayashi et al. [2] found a significantly smaller incidence of recurrence in the group of patients with lymphocytic infiltration, compared to the group of patients without lymphocytic infiltration.

However, the presence of lymphocytic infiltration as part of the immune response has a significant impact on tumor variables, such as size of tumor, local invasiveness, incidence of lymphogenic and hematogenic metastases. The absence of lymphocytic infiltration is a poor prognostic factor in patients with invasive tumors. In addition, the absence of lymphocytic infiltration is a poor prognostic factor for the incidence of lymphogenic and hematogenic metastases, as well as for a histologic type of tumor [13, 14].

Most patients are older than 45 years and represent two thirds of examined patients. Older age as a poor prognostic factor was described earlier. Using univariate analysis of 234 patients, Bellantone et al. [15] have reported that survival is significantly affected by age ($p = 0.0001$), tumor size ($p = 0.018$), extrathyroid expansion ($p = 0.000001$), lymphogenic metastases ($p = 0.03$), and distant metastases ($p = 0.0149$). A study by Mazzaferri and Kloss [16] confirmed that the main factor affecting the disease prognosis is the age, which is confirmed by our study.

In our study, papillary carcinoma occurs in females in 83.8% of cases. Cancer was most commonly reported in women in the fifth decade of life. In men, it occurs more frequently in the sixth decade of life. In groups with present or absent lymphocytic infiltration, the results of age and sex show that females are dominant in both groups, except that in the group with LI the female sex is more prevalent.

The male sex aged over 60 years, tumors over 4 cm in size, a poorly differentiated histological type of tumor, and the presence of hematogenic metastases in a multivariate analysis are important factors of poor prognosis for mortality in differentiated thyroid carcinoma [15]. Similar results were obtained in our study. The male sex, according to a study by Cunningham et al. [17], has a worse prognosis in differentiated thyroid carcinoma ($p = 0.003$), but does not affect the recurrence.

In our study, cervical lymphogenic metastases were verified in 25.7% of patients, and hematogenic metastases in 8% of patients, which correlates with the results of other authors. The incidence of relapse in the form of lymphogenic metastases (level III) was recorded in 16% of patients, which also corresponds to the results of similar studies. Similar results are found in a large study by Gilliland et al. [18], where, with the association of lymphogenic metastases with relapse, they reported greater tumor-specific mortality. The study by Mazzaferri and Kloss [16] from 2001 found that bilateral jugular metastases and mediastinal metastases are poor prognostic factors. In our study, the presence of lymphogenic metastases does not affect survival, while the presence of hematogenic metastases significantly increases mortality in the studied group of patients.

Our study showed that invasive tumors that show infiltrative growth, compared to healthy thyroid tissue as well as in relation to the gland capsule and prethyroid muscles, lymph, and blood vessels or trachea, represent a poor prognostic factor. In our series, 28 patients had infiltrative tumors. Infiltration of the gland capsule appeared in 14 patients; infiltration of prethyroid muscles was confirmed in 13 patients, and infiltration of all layers in front of the gland and even on the skin appeared in one patient.

In the group without hematogenic metastases, cancer-specific mortality was significantly dependent on the age of over 40 years, on the tumor size of more than 1.5 cm with invasive tumors, with lymphogenic metastases present. In our study, mortality was significantly higher in patients with invasive extrathyroid tumors, which corresponds to the results of other authors [17].

Rare forms of papillary carcinoma were recorded in 12% of patients – as a follicular variant of papillary carcinoma. Shaha [10] published the last TNM classification of cancers of the thyroid gland and confirmed that the clinical stages of the disease to assess risk factors are more useful than histopathological grouping of patients, because histological stages overestimate the biological characteristics of many N1b tumors.

Given that all patients underwent total thyroidectomy, multifocality as a poor prognosis factor is reduced to a minimum. In our study, multifocality of the tumor did not affect survival.

In our study, tumors T1 and T2 represent a good prognostic factor, while larger tumors with extrathyroid expansion are a poor prognostic factor. Most studies that examine the importance of the size of the primary thyroid cancer suggest that T1 tumors up to 10 mm in size are a favorable prognostic factor, which proved right in our study [19].

Clinical staging of the disease was more useful than TNM pathological staging of the disease as a predictor of prognosis in a study of 5,768 patients with papillary thyroid carcinoma, done by Ito et al. [20]. Cancer-specific survival was significantly lower in groups T4a and T4b with tumors with extrathyroid invasion. The largest number of thyroid cancers is in the first and the second stage of the disease, and it is expected that the number of high-risk patients is reduced, which fits the results obtained in our study [21].

In our study, the absence of LI is a poor prognostic factor for the occurrence of hematogenic metastases, as well as recurrence.

Chronic lymphocytic thyroiditis represents a favorable prognostic factor in our study group ($p < 0.0001$), while local invasiveness and extrathyroid expansion were significantly lower in the group of patients with lymphocytic thyroiditis present ($p < 0.0001$). In our group, we also had significantly lower survival in patients who have no LI.

The etiological relationship between thyroid cancer and lymphocytic infiltration remains ambiguous, as it is not clear whether lymphocytic thyroiditis is induced by neoplasm or the presence of lymphocytic thyroiditis induces the neoplastic process. A second series of patients showed that patients with chronic thyroiditis have a lower level of TNM at diagnosis. It was demonstrated that cytotoxic T lymphocytes are most frequent, and can secrete interleukin-1, which inhibits tumor growth [22]. During 11 years of follow-up, Kimura et al. [23] reported a lower incidence of recurrence and cancer-specific mortality in patients with present lymphocytic thyroiditis. In a study of 1,533 patients, Kashima et al. [24] reported a 5% cancer-specific mortality and an 85% 10-year period without relapse in the group of patients without lymphocytic thyroiditis.

In our study of a group of patients without LI, there was a significantly higher incidence of recurrent disease in the form of hematogenic metastases. In the group with the presence of LI, relapses were exclusively lymphogenic metastases. Since lymphogenic metastases do not affect survival, and hematogenic metastases significantly reduce survival, we can say that the absence of LI is a poor prognostic

factor for cancer-specific survival. Other studies suggest that cervical metastases are found in 50–80% of cases of papillary carcinoma, most commonly in the central section of the neck (level VI), followed by middle jugular (level III), supraclavicular (level IV), and subdiaphragmatic node (level I) [25]. In a study by Mazzaferri [26], it was found that bilateral jugular metastases and mediastinal metastases are poor prognostic factors and influence recurrence and survival.

REFERENCES

- Li Volsi VA. The pathology of autoimmune thyroid disease. *Thyroid*. 1994; 4(3):333–9.
- Matsubayashi S, Kawai K, Matsumoto Y, Mukuta T, Morita T, Hirai K, et al. The correlation between papillary thyroid carcinoma and lymphocytic infiltration in the thyroid gland. *J Clin Endocrinol Metab*. 1995; 80(12):3421–4.
- Iglesia MD, Parker JS, Hoadley KA, Serody JS, Perou CM, Vincent BG. Genomic analysis of immune cell infiltrates across 11 tumor types. *J Natl Cancer Inst*. 2016; 108(11).
- Kuo CY, Liu TP, Yang PS, Cheng SP. Characteristics of lymphocyte-infiltrating papillary thyroid cancer. *J Cancer Res Pract*. 2017; 4(3):95–9.
- Pusztaszeri MP, Faquin WC, Sadow PM. Tumor-associated inflammatory cells in thyroid carcinomas. *Surg Pathol Clin*. 2014; 7(4):501–14.
- Li B, Severson E, Pignon JC, Zhao H, Li T, Novak J, et al. Comprehensive analyses of tumor immunity: implications for cancer immunotherapy. *Genome Biol*. 2016; 17(1):174.
- Cunha LL, Marcelio MA, Ward LS. The role of the inflammatory microenvironment in thyroid carcinogenesis. *Endocr Relat Cancer*. 2014; 21(3):85–103.
- Lee JH, Kim Y, Choi JW, Kim YS. The association between papillary thyroid carcinoma and histologically proven Hashimoto thyroiditis: a meta-analysis. *Eur J Endocrinol*. 2013; 168(3):343–9.
- Loh KC, Greenspan FS, Dong F, Miller RT, Yeo PP. Influence of lymphocytic thyroiditis on the prognostic outcome of patients with papillary thyroid carcinoma. *J Clin Endocrinol Metab*. 1999; 84(2):458–63.
- Shaha AR. TNM classification of thyroid carcinoma. *World J Surg*. 2007; 31(5):879–87.
- Liu LH, Bakhos R, Wojcik EM. Concomitant papillary thyroid carcinoma and Hashimoto thyroiditis. *Semin Diagn Pathol*. 2001; 18(2):99–103.
- Ito Y, Miyauchi A, Jikuzono T, Higashiyama T, Takamura Y, Miya A, et al. Risk factors contributing to a poor prognosis of papillary thyroid carcinoma: validity of UICC/AJCC TNM classification and stage grouping. *World J Surg*. 2007; 31(4):838–48.
- Bagnasco M, Venuti D, Paolieri F, Torre G, Ferrini S, Canonica GW. Phenotypic and functional analysis at the clonal level of infiltrating T lymphocytes in papillary carcinoma of the thyroid: prevalence of cytotoxic T cells with natural killer-like or lymphokine-activated killer activity. *J Clin Endocrinol Metab*. 1989; 69(4):832–6.
- Van Savell H Jr, Hughes SM, Bower C, Parham DM. Lymphocytic infiltration in pediatric thyroid carcinomas. *Pediatr Dev Pathol*. 2004; 7(5):487–92.
- Bellantone R, Lombardi CP, Boscherini M, Ferrante A, Raffaelli M, Rubino F, et al. Prognostic factors in differentiated thyroid carcinoma: a multivariate analysis of 234 consecutive patients. *J Surg Oncol*. 1998; 68(4):237–41.
- Mazzaferri EL, Kloss RT. Clinical review 128: Current propositions to primary therapy for papillary and follicular thyroid cancer. *J Clin Endocrinol Metab*. 2001; 86(4):1447–63.
- Cunningham MP, Duda RB, Recant W, Chmiel JS, Sylvester JA, Fremgen A. Survival discriminates for differentiated thyroid cancer. *Am J Surg*. 1990; 160(4):344–7.
- Gilliland FD, Hunt WC, Morris DM, Key CR. Survival discriminates for differentiated thyroid cancer. A population-based study of 15,698 cases from the Surveillance, Epidemiology and End Results (SEER) program 1973–1991. *Cancer*. 1997; 79(3):564–73.
- Ito Y, Kudo T, Takamura Y, Kobayashi K, Miya A, Miyauchi A. Lymph node recurrence in patients with N1b papillary thyroid carcinoma who underwent unilateral therapeutic modified radical neck dissection. *World J Surg*. 2012; 36(3):593–7.
- Ito Y, Kudo T, Kobayashi K, Miya A, Ichihara K, Miyauchi A. Prognostic factors for recurrence of papillary thyroid carcinoma in the lymph nodes, lung, and bone: analysis of 5,768 patients with average 10-year follow-up. *World J Surg*. 2012; 36(6):1274–8.
- Roh JL, Kim JM, Park CI. Central lymph node metastasis of unilateral papillary thyroid carcinoma: patterns and factors predictive of nodal metastasis, morbidity, and recurrence. *Ann Surg Oncol*. 2011; 18(8):2245–50.
- Wu MH, Shen WT, Gosnell J, Duh QY. Prognostic significance of extranodal extension of regional lymph node metastasis in papillary thyroid cancer. *Head Neck*. 2015; 37(9):1336–43.
- Kimura H, Yamashita S, Namba H, Tominaga T, Tsuruta M, Yokoyama N, et al. Interleukin-1 inhibits human thyroid carcinoma cell growth. *J Clin Endocrinol Metab*. 1992; 75(2):592–602.
- Kashima K, Yokoyama S, Noguchi S, Murakami N, Yamashita H, Watanabe S, et al. Chronic thyroiditis as favorable prognostic factor in papillary thyroid carcinoma. *Thyroid*. 1998; 8(3):197–202.
- Lee YC, Shin SY, Kwon KH, Eun YG. Incidence and clinical characteristics of prelaryngeal lymph node metastasis in papillary thyroid cancer. *Eur Arch Otorhinolaryngol*. 2013; 270(9):2547–50.
- Mazzaferri EL. Management of low risk differentiated thyroid cancer. *Endocr Pract*. 2007; 13(5):4987–512.

CONCLUSION

Lymphocytic infiltration surrounding or inside the tumor might be useful in establishing a good prognosis.

This research has shown that lymphocytes in tissue as part of the immune response have a good effect on factors related to the tumor characteristics such as size, invasiveness, extrathyroid tumor growth, and incidence of hematogenous metastases.

Лимфоцитна инфилтрација као прогностички фактор папиларног карцинома штитасте жлезде

Александар Филиповић¹, Љиљана Вучковић²

¹Универзитет Црне Горе, Медицински факултет, Клинички центар Црне Горе, Одељење ендокрине хирургије, Подгорица, Црна Гора;

²Универзитет Црне Горе, Медицински факултет, Клинички центар Црне Горе, Клиника за патологију, Подгорица, Црна Гора

САЖЕТАК

Увод/Циљ Циљ рада је био да утврди да ли присуство лимфоцитне инфилтрације представља повољан прогностички фактор за преживљавање код класичне форме папиларног карцинома штитасте жлезде.

Метод У ретроспективну студију укључено је 105 болесника лечених због папиларног карцинома штитасте жлезде у периоду од седам година (2010–2017). Болесници старости 12–84 година су подељени у две групе: са лимфоцитном инфилтрацијом (74% болесника) и без ње. За идентификацију Т и Б лимфоцита коришћена су анти-ЦД3 и анти-ЦД20 антитела. Каплан–Мејерова крива је коришћена за поређење временски зависних варијабли.

Резултати Одсуство лимфоцитних инфилтратата је лош прогностички фактор за преживљавање код болесника са инва-

зивним екстратироидним туморима ($p < 0,0001$) и у односу на појаву лимфогених и хематогених метастаза ($p < 0,0001$). Хронични лимфоцитарни тироидитис представља повољан прогностички фактор за преживљавање у нашој испитиваној групи ($p < 0,0001$).

Закључак Лимфоцити у ткиву као део имуног одговора имају позитиван утицај на екстратироидни раст тумора и мању учесталост лимфогених и хематогених метастаза. Присуство лимфоцитне инфилтрације представља повољан прогностички фактор за преживљавање код класичне форме папиларног карцинома штитасте жлезде.

Кључне речи: папиларни карцином тироидеје; лимфоцитна инфилтрација; прогностички фактори